ORIGINAL ARTICLE

ÖZGÜN ARAŞTIRMA

Clinical Characteristics and Treatment Outcomes of Patients with Malignant Extracranial Germ Cell Tumors: A 20-Year Single-Center Experience

Ekstrakraniyal Malign Germ Hücreli Tümör Tanılı Hastaların Klinik Özellikleri ve Tedavi Sonuçları; 20 Yıllık Tek Merkez Deneyimi

Funda Tayfun Küpesiz (0000-0003-2513-7188), Gülen Tüysüz (0000-0001-6613-5539), Ayşe Nur Akınel (0000-0003-1121-5202), Ayşegül Tekneci (0000-0001-9378-4091), Ayşe Çiğdem Sivrice (0000-0002-3332-8120), Mustafa Melikoglu* (0000-0001-9646-3787), Hadice Elif Pestereli** (0000-0003-4572-5470), Osman Alphan Küpesiz (0000-0001-8827-5567), Elif Güler (0000-0001-8072-2561)

Akdeniz University Faculty of Mecicine, Department of Pediatric Hematology and Oncology, Antalya, Turkey *Akdeniz University Faculty of Mecicine, Department of Pediatric Surgery, Antalya, Turkey **Akdeniz University Faculty of Mecicine, Department of Pathology, Antalya, Turkey



Abstract

Introduction: Germ cell tumors account for 2–3% of all pediatric tumors. The aim of this study was to evaluate the clinical features and treatment outcomes of pediatric patients treated and followed up for extragonadal MGCTs in our center. **Materials and Methods:** A total of 41 patients diagnosed with MGCTs in the pediatric oncology department of Akdeniz University between June 1999 and June 2019 were evaluated retrospectively.

Results: Twenty-nine (71%) of the patients were girls and female dominance (p<0.001). The median age was 3.22 (0–18) years. The most patients in the \leq 5year age group (p<0.001). Nineteen (44%) of the tumors were gonadal and 22 (54%) were extragonadal. The most common histolology of MGCTs were yolk sac tumor (36%), mixed GCTs (29%), immature teratoma (20%), and dysgerminoma (15%). Twenty-five (61%) patients presented with advanced stage disease and 37 patients (90%) were treated with chemotherapy. The patients with stage I testicular and stage I ovarian germ cell tumors underwent complete tumor resection followed by a watch-and-wait approach with alpha fetoprotein monitoring without chemotherapy. Of six patients with relapse/refractory disease, two patients survived. Two patients who underwent autologous stem cell transplantation showed complete response but later died due to infection. The median follow-up period of the patients was 34.9 (4–190.6) months and the 10-year overall and disease-free survival rates were 77.1±6.8% 77.1±6.8%. Two relapsed refractory patients who underwent autologous transplantation survived at a mean of 33.21 months.

Conclusions: The clinical features and treatment outcomes of the patients in our study were consistent with the literature. The fact that most of our patients were symptomatic at presentation and had advanced stage disease when diagnosed highlights the importance of detailed evaluation and examination. Although good outcomes are achieved in patients with early stage disease, new treatment approaches are needed for patients with advanced and relapsing disease

Keywords

Extracranial, malignant, germ cell tumor, child

Anahtar kelimeler

Ekstrakranial, malign, germ hücreli tümör, çocuk

Received/Geliş Tarihi : 21.10.2020 Accepted/Kabul Tarihi : 02.04.2021

DOI:10.4274/jcp.2021.0023

Address for Correspondence/Yazışma Adresi: Elif Güler MD, Akdeniz University Faculty of Mecicine, Department of Pediatric Hematology and Oncology, Antalya, Turkey E-mail: elifguler@akdeniz.edu.tr

Öz

Giriş: Germ hücreli tümör tüm pediatrik tümörlerin %2-3'ünü oluşturur. Özellikle platin bazlı kemoterapi rejimlerinin uygulanmasından sonra sağ kalım oranları %85'lerden fazladır. Malign germ hücreli tümörler (MGHT) çocuklarda oldukça heterojen bir gruptur. Bu çalışma ile ekstrakraniyal MGHT tanılı hastalarımızın klinik özellikleri ve tedavi sonuçlarının değerlendirilmesi amaçlandı.

Gereç ve Yöntem: Akdeniz Üniversitesi Çocuk Onkoloji Kliniği'nde 1999 –2019 Haziran tarihleri arasında ekstrakraniyal MGHT tanısı alan 41 hasta geriye dönük olarak değerlendirildi.

Bulgular: Hastaların 29 (%71) `i kız olup K/E cinsiyet oranı: 1,75 olup anlamlı olarak kız cinsiyet hakimdi (p<0.001). Ortanca tanı yaşı 3,22 yıl (0-18 yaş) olup hastalar ağırlıklı olarak (%56 hasta) \leq 5 yaş idi (p<0.001). Tümörlerin 19 (%44) `ü gonadal, 22 (%54) `ü ekstragonadal olup en sık ekstagonadal yerleşim yeri sakrokoksigeal bölge (%22) idi. Histolojik değerlendirmede sırasıyla yolk sak tümörü (%36), mikst GHT (%29), immatür teratom (%20) ve disgerminom (%15) saptandı.

Hastaların 25 (%61)'i ileri evre hastalık ile başvurmuştu. Hastaların 37 (%90)'ına kemoterapi verildi. Evre I testis ve evre I over GHT hastalarında tümörün cerrahi olarak tam çıkartılmasının ardından α FP değerleri takip edilerek "bekle ve izle" yaklaşımı ile kemoterapi verilmedi. Tanı sonrası relaps refrakter hastalık ile seyreden 6 hastanın ikisi progresif hastalıktan kaybedildi. Otolog kök hücre nakli yapılan iki hastada nakil sonrası kür sağlanmasına rağmen enfeksiyon nedeni ile kaybedildi. Hastaların ortanca izlem süresi 34.9 ay (4-190,6 ay), 5 ve 10 yıllık genel ve hastalıksız yaşam oranları 81.9±6.3%, 81.9±6.3% ve 77.1±6.8% 77.1±6.8 ve %77,1±6.8 olarak bulundu. Nakil yapılan iki hastanın sağkalım süresi ortalama 33.21 ay olarak hesaplandı.

Sonuç: Ekstrakraniyal MGHT lerin tedavisinde, konservatif cerrahi, evre I hastalar için "bekle ve gör" yaklaşımı ve platin bazlı kemoterapi rejimleri ile başarılı sonuçlar alınmaktadır. İlk başvuruda hastaların yakınmalarının olmasına rağmen çoğu hastanın ileri evre hastalık ile başvurduğunun saptanması hekimlerin ayrıntılı değerlendirme ve muayenelerinin önemine dikkat çekmektedir. Erken evre hastalarda sonuçlar başarılı iken ileri evre ve relaps hastalarda yeni tedavi yaklaşımlarına ihtiyaç vardır.

Introduction

Malignant germ cell tumors (MGCTs) constitute 3.5% of all childhood cancers occurring before the age of 15 years [1]. GCTs originate from primordial germ cells that migrate from the yolk sac to the gonads during embryogenesis [2]. The abnormal or interrupted migration of these primordial germ cells determines the location of the tumor. About 60% of pediatric GCTs are located in extragonadal sites [3]. Extragonadal GCTs are located on the midline in the pineal area (6%), mediastinum (7%), retroperitoneum (4%), and sacrococcygeal area (42%), while gonadal GCTs can occur in the ovary (24%) or testis (9%) [4, 5].

While 90% of GCTs in adults are gonadal, only 40% of GCTs in children are located in the gonads [3, 6]. GCTs are highly heterogeneous in terms of location, clinical signs, and histological type [6, 7]. The most common extragonadal site in children is the sacrococcygeal area. Patients' presenting symptoms and examination findings vary according to tumor location and histological type [8-10].

Alpha fetoprotein (α FP) and beta human chorionic gonadotropin (β HCG) are tumor markers used in diagnosis and follow-up. Yolk sac tumors produce α FP. All choriocarcinomas and some dysgerminomas, seminomas, and embryonal carcinomas produce β HCG. Tumor marker monitoring is important in diagnosis and the evaluation of recurrence [11].

Although surgical resection of the mass is the main treatment approach for most GCTs, chemotherapy should be added to treatment if the tumor cannot be completely resected or has malignant histology.

The treatment of MGCTs is among the major achievements in clinical oncology. Complete response to treatment was first achieved in 1970s with the use of combination chemotherapies such as vincristine, actinomycin D, and cyclophosphamide (VAC regimen). However, with the addition of cisplatin to combination chemotherapy (PVB regimen) the survival rates for children with MGCT's ranging from 75% to more than 90% [1, 7, 12]. The introduction of platinum drugs for the treatment of GCTs was a milestone, and every combination chemotherapy regimen successful in the treatment of MGCTs to date has included a platinum compound.

Objective: The aim of this study was to evaluate the clinical features and treatment outcomes of pediatric patients treated and followed up for extracranial MGCTs in our center.

Materials and Methods

The clinical characteristics and treatment outcomes of patients diagnosed with extracranial MGCTs in the pediatric hematology and oncology department of Akdeniz University between June 1999 and June 2019 were evaluated retrospectively. The patients' clinical follow-up information, radiological findings, and pathology and laboratory data were obtained from oncology follow-up charts, and hospital records. MGCT staging was done according to location using the Children's Oncology Group (COG) ovarian, testicular, and extragonadal staging systems [13]. After obtaining local ethics committee approval (KAEK-23.09.2020/732), the study was performed.

Results

Seventy-three patients were diagnosed and treated for GCT in our center between June 1999 and June 2019. Of these, 70 were extracranial. The 41 patients whose extracranial GCTs were diagnosed as malignant were included in the study. The patients' mean age was 6.41 (±6.16) years and the median age was 3.08 years (1 day to 18.1 years). Twenty-nine (71%) of the patients were girls (female/male ratio: 2.42), with statistically significant female dominance (p<0.001). The mean and median ages at diagnosis were $6.34 \pm$ 5.74 years and 3.2 (0.1-16.5) years for girls and 6.58 \pm 7.35 years and 2.27 (1-18.1) years for boys. Fiftysix percent (n=23) of the patients were aged 5 years or younger, 15% (n=6) were between 6 and <11 years of age, and 29% (n=12) were aged 11 years or older (p<0.001). The clinical and laboratory characteristics of the patients are presented in Table 1.

The most common presenting symptoms were abdominal pain and abdominal swelling, in 15 patients (37%). Other presenting symptoms included painless testis swelling in 6 patients (15%), hip pain in 7 (17%) patients, vaginal bleeding in 3 (7%), and painful urination and chest pain in 1 patient (2.4%). Masses were detected incidentally in 8 patients (20%) who were asymptomatic.

In terms of location, 54% (n=22) of the tumors were extragonadal and 44% (n=19) were gonadal. The most common extragonadal site were the sacrococcygeal region, in 9 patients (22%) and retroperitoneal region in 5 patients (12,2%). There were also less common locations (3 mediastinum, 3 vaginal, 1 cervical,1 renal). Patients with mediastinal tumors did not have any syndromic features.

Twelve (29.3%) of the gonadal localized tumors were originated from the ovary and seven (17.1%)

tumors from the testis. Bilateral gonadal GHT was not detected.

The ovarian tumors were most frequent in the ages groups over 5 years. The test is tumors were most frequent in the age groups < 5 years and over 10 years. The mean age of the 22 patients with extragonadal MGCT was 2.98 \pm 4.39 years. Adolescents predominated among patients with gonadal tumors (n=10), while the majority of the children with extragonadal MGCT were aged 5 years or younger (n=14) (p<0.001). The mean and median ages at diagnosis were 14.95 \pm 7.81 years, 10.48 (1.5-15) years for mediastinal tumors. Girls predominated in both groups.

In diagnostic evaluation, α FP and β HCG were measured in all patients and α FP value was high in 29 (70.7 %) patients whereas β HCG was high in 9 patients (22%). Eight patients had α FP and β HCG values within the normal range for their age. Four of these patients were mixed GCT, 2 were dysgerminoma, 1 patient was immature teratoma and yolk sac tumor.

Surgery was performed at time of diagnosis in 27 patients (66%), while 14 patients (34%) were diagnosed with biopsy. Unilateral salpingo-oopherectomy was performed in all patients with ovarian MGCTs (n:12) and radical orchiectomy was performed in all patients with testicular MGCTs(n:7). Five patients (41%) with ovarian GCT had stage I disease and the others were stage III or IV. Half of the patients who underwent radical orchiectomy were evaluated as stage I. Of the extragonadal GCTs, 59% (n=13) were removed by complete or near-complete surgical resection, and 76% (n=16) of the patients were stage III-IV disease.

Distribution of MGCTs by stage is presented in Table 1. Twelve (29%) of the patients had stage I, 4 (10%) had stage II, 15 (37%) had stage III, and 10 (24%) had stage IV disease. The most common site of distant organ metastasis was the lung, in 5 patients (90%).

Histopathologic classification of the tumors was 15 (36%) yolk sac tumors, 12 (29%) mixed GCTs, 8 (20%) immature teratomas, and 6 (15%) dysgerminomas.

Patients with stage I testicular GCT and some patients with ovarian GCT underwent complete tumor resection followed by a watch-and-wait approach with tumor marker monitoring, and did not receive chemotherapy. Thirty-seven (90%) of the patients were given chemotherapy according to tumor location, histopathologic type, and stage. One patient was treated with the EP (etoposide, cisplatin) regimen, while the BEP (bleomycin, etoposide, cisplatin) protocol was used in the other 36 patients. In stage I patients who received chemotherapy, the tumor was located in the ovary (n = 3), testis (n = 3), and extragonadal (n = 4). Histopathological diagnosis of these tumors were determined as mixed GCT (n = 4), 3 yolksac (n = 3), dysgerminoma (n = 3), and immature teratoma (n = 2).

Twelve of 16 patients with stage I-II disease received chemotherapy. The median number of cycles received by these patients was 4 (min:2-max:8), while that of the 25 patients with stage III-IV disease was 6 (min:1-max:10).

Four patients were found to have refractory disease after diagnosis, and another 2 patients relapsed at a mean of 24,92 (min:10.36-max:39.48) months after diagnosis. Relapse disease occurred at the primary tumor site. One patient died due to sepsis after chemotherapy. Two patients who underwent autologous stem cell transplantation achieved remission but later died due to lung infection and acute respiratory distress syndrome. Two relapsed refractory patients who underwent autologous transplantation survived at a mean of 33.21 months.The characteristics of patients with refractory and relapsing disease are shown in Table 2.

The median follow-up time was 34.9 (4-190.6) months and the 5- and 10-year overall and disease-free survival rates were $81.9\pm6.3\%$, $81.9\pm6.3\%$ and $77.1\pm6.8\%$ (respectively) (Graphic 1). Analyses of survival rates revealed no statistically significant relationships with sex, tumor location, disease stage, or tumor histology (Table 3).

		Gonadal Location	Extragonadal Location	Total N (%)
Patient number, n (%)		19 (46,4%)	22 (53.6 %)	41 (100%)
Age group, n (%)				
	≤ 5	4 (9.6%)	14 (34.4%)	18 (44%)
	>5-< 11	5 (12.2%)	1 (2.4%)	6 (26.7%)
	≥ 11-18	10 (24,4 %)	2(4.8%)	12 (29.3%)
Sex				
	Female	12 (29.3%)	17 (41.4%)	29 (70.7%)
	Male	7 (17.1%)	5 (12.2 %)	12 (29.3%)
Histology				
	Immature Teratoma	2 (4.8%)	6 (14.8 %)	8 (19.6%)
	Yolk Sac	5 (12.2%)	10 (24.3%)	15 (36.5%)
	Dysgerminoma	5 (12.2%)	1 (2.4%)	6 (14.6%)
	Mixed GCT	7 (17.1%)	5 (12.2%)	12 (29.3%)
Surgery procedure				
	Biopsy	1 (2.4%)	13 (31.7%)	13 (31.7%)
	Subtotal resection		1 (2.4%)	2 (4.8%)
	Total resection*	18 (33.2 %)	8 (19.6%)	22 (52.8%)
Stage				
	Ι	8(19.7%)	4 (9.6%)	12 (29.3%)
	II	2 (4.8%)	2 (4.8%)	4 (9.6%)
	III	5(13%)	10 (24%)	15 (37%)
	IV	4 (9.4 %)	6 (14.6%)	10 (24%)
Relapse				
	Yes	-	6 (14.6%)	6 (14.6%)
	No	19(46.2%)	16 (39.4%)	35 (85.6%)

Discussion

Pediatric GCT's are rare tumors. Its incidence and histologic features vary depending on the primary tumor site and the patient's gender and age [8-10]. In

a retrospective study by Islam Nasir et al. evaluating 207 pediatric patients with GCT, malignant tumors were more common than benign tumors and 80% were gonadal [14]. Lin et al. reported that 75% of 127

Table 2	. Char	acteristics	s of patients with a	refractory and rel	apsing disea	se		
Patient	Sex	Age (years)	Diagnosis	Location	Primary CT	Time from Diagnosis to Relapse	Relapse Treatment	Final outcome
1	F	0.9	Stage 3 Yolk sac	Retroperitoneal	4 BEP	First relapse: 13 months Second relapse: 27 months	3 ICE + autologous SCT	Death (Disease-free)
2	М	0.1	Stage 2 Immature teratoma	Intraabdominal	2 BEP	Refractory disease	1 ICE	Death (Progressive disease)
3	F	2.9	Stage 3 Yolk sac	Sacrococcygeal	3 BEP	Refractory disease	7 ICE	Surviving disease- free
4	F	1.4	Stage 2 Mixed GCT (IT+YS)	Retroperitoneal	4 BEP	Refractory disease	2 ICE + Surgery + RT	Death (Progressive disease)
5	F	3.1	Stage 4 Yolk sac	Bladder	4 BEP	Refractory disease	6 BEP + Surgery + Autologous SCT	Death (Disease-free)
6	F	2.5	Stage 4 Mixed GCT (embryonal carcinoma + YS)	Retroperitoneal	6 BEP + Surgery	First relapse: 11 months	2 BEP + Surgery + RT	Surviving disease- free

CT: Chemotherapy, F: Female, M: Male, Mixed GCT: Mixed germ cell tumor, BEP: Bleomycin, etoposide, cisplatin, ICE: Ifosfamide, carboplatin, etoposide, SCT: Stem cell transplantation, IT: Immature teratoma, YS: Yolk sac, RT: Radiotherapy

Table 3. Analysis for Overall Survival And	Dissease Free Survival in Pediatric Pat	tient With Extracranial Germ Cell Tumors

Characteristic		OS rate (%)			DFS rate(%)		1
Characteristic		5 year	10 year	– p-value	5 year	10 year	- p-value
Sex	Male	83.3 ± 10.8	83.3 ± 10.8	206	83.3±10.8	83.3±10.8	550
	Female	80.7 ± 8.0	80.7 ± 8.0	.896	73.8 ± 8.6	73.8 ± 8.6	.553
Histology	Immature teratoma	62.5 ± 17.1	62.5 ± 17.1		62.5 ± 7.1	62.5 ± 7.1	.282
	Yolk sac tumor	70.6 ± 12.6	70.6 ± 12.6	.067	72 ± 12	72 ± 12	
	Dysgerminoma	100	100		100	100	
	Mixed GCT	100	100		81.9±11.6	81.9±11.6	
Age at diagnosis, year	≤ 5	71.5 ± 10.1	71.5 ± 10.1	.213	62.2 ± 10.8	62.2 ± 10.8	.073
	5-10	100	100		100	100	
	≥11	91.7 ± 8	91.7 ± 8		91.7 ± 8	91.7 ± 8	
Stage of tumors	Stage I-II	93.8 ± 6.1	93.8 ± 6.1	.138	87.1 ± 8.6	87.1 ± 8.6	.238
	Stage III-IV	73.7 ± 9.5	73.7 ± 9.5		70.5 ± 8.7	70.5 ± 8.7	
Location	Gonadal	89.5 ± 7	89.5 ± 7	.292	89.5 ± 7	89.5 ± 7	.092
	Extragonadal	74.8 ± 10	74.8 ±10		65 ±10.9	65 ±10.9	

Mixed GCT: Mixed germ cell tumor

pediatric patients with GCT's had malignant gonadal GCT [15]. We treated 73 GCT patients in our center in a period of 20 years, but our study only included the 41 (56%) patients with MGCT.

The reason for the high rate of malignancy among these patients may be that patients with GCTs that completely resected and found to be benign were not referred to pediatric oncology centres.

In the Children's Cancer and Leukemia Group (CCLG; United Kingdom) study involving extracranial GHTs; It was reported that the most common yolk sac tumor (49%) and mixed MGHT (35%) were observed [16]. Mixed GHT was reported as the most common MGCT in another study [17]. Islam et al. also showed that yolk sac tumor (44%), mixed GCT (20%), and dysgerminoma (16%) were most common in children under 18 years of age [14]. The most common GCT was yolk sac tumor (36%) and second was mixed GCT (29%) in our series.

Germ cell tumors have two peak incidence, before 3 years of age and adolescence, but most of the patients

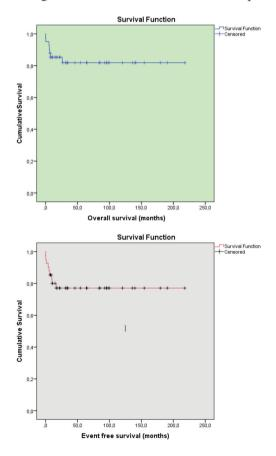

Graphic 1. Overall - event free survival and

are younger than 3 years. The median age at diagnosis varied between 3 months and 14 years months in the reported series [15, 18, 19]. The age distribution in our series is similar to that reported in the literature and 44 % of patients were younger than 5 years and 29 % older than 11 years.

Ovarian GCTs are more common in adolescents and young adults and mostly unilateral [6, 14, 20]. In our series, ovarian tumors were seen more frequently over the age of 11 (58%) and dysgerminoma was the most common histopathologic type as reported in the literature [1, 7, 11]. The incidence of testicular GCTs peaks before the age of 3 years and again in early adolescence [7, 21]. While the most common testicular MGCT under the age of three is a yolk sac tumor, mixed MGHT or seminoma is seen after adolescence [18, 22]. However, of the 7 testicular tumors in our series, yolk sac and mixed GCT were most common, and the patients were all younger than 5 or older than 15 years of age.

Extragonadal GCTs are most frequently located in the sacrococcygeal region in early childhood, while the mediastinum is the most common site in adolescents and young adults [17]. Sacrococcygeal teratomas account for 78% of extragonadal GCTs. No teratomas were included in this study, but the sacrococcygeal region was still the most common extragonadal location (41%). All patients with these tumors were aged 3 years or younger and the female/male ratio was 3.5. In our study, the most common tumor location in early childhood was consistent with the literature, whereas gonadal location was most common in the adolescent period. As in our study, Drozynska et al. reported that the sacrococcygeal location was most common in early childhood and gonadal location was most common in adolescence [17].

Acute abdomen is common sign of ovarian tumors, with up to 10% of ovarian tumors causing acute abdomen due to ovarian torsion, rupture, or hemorrhage [23, 24]. In children with ovarian torsion, the masses are generally solid and the incidence of malignancy is lower [25]. Our series included 2 patients who presented with and were operated for acute abdomen. For ovarian masses that do not present with acute abdomen, preoperative α FP and β HCG assessment and radiological evaluation to determine tumor size and solid/cystic structure are helpful in determining the surgical approach.

Eighty percent of the patients had mass-related symptoms and only 10% were diagnosed at stage I while 61% of the patients presented with advanced stage. As this study was based on a retrospective data analysis, we could not obtain information about the time from symptom onset to diagnosis from the patients' files. However, the high rate of diagnosis at later disease stages suggests that patients' complaints require more careful consideration by both families and physicians and that detailed examination by physicians can get help from ultrasonography which is a cheap, accessible, and effective method for the initial evaluation of a mass.

The tumor markers α FP and β HCG are useful in diagnosis, in the early detection of relapse and followup. High α FP and β HCG levels were detected in 70.7 % and 22% of patients in this study, respectively. Especially in low-risk patients followed up without chemotherapy after surgical resection, monitoring serum α FP levels for recurrence is part of treatment management and patient follow-up [15, 26]. COG AGCT0132 study demonstrated the correlation between tumor marker (aFP) not decreasing at the expected rate and poor prognosis (31).

GCTs can be treated successfully with complete surgical resection, accurate histopathologic diagnosis, and appropriate chemotherapy. Testicle-sparing surgery has no place and radical orchiectomy is performed with testiculer MGCT patients [18]. In patients with stage I testicular tumors, treatment is considered complete with complete tumor resection, inguinal orchiectomy with high cord ligation, and normalization of tumor markers [27, 28].

In patients with stage I ovarian tumors, treatment is considered completed with unilateral salpingooophorectomy. Only salpingo-oophorectomy was performed in 10 patients whose operation was planned, and chemotherapy was not given.

In surgical staging, 4 patients were evaluated as stage III and 3 patients were evaluated as stage IV due to peritoneal lavage or retroperitoneal lymph node positivity or involvement of adjacent structures. Among our patients who underwent complete mass removal, there was only one (stage I patient) recurrence.

Immature teratomas are graded according to their immature neuroepithelial tissue content, and the histological grade and malignant tissue content of the tumor are more important determinants of biological behavior than tumor stage. Surgical treatment is sufficient for immature teratomas that are not malignant. However, there are also studies showing that grade 2-3 (high grade) immature teratomas respond to the chemotherapy regimens used for MGCTs [23, 29]. Among our patients, chemotherapy was given to 2 patients with high-grade immature teratomas because α FP value did not return to within the normal range after surgical treatment.

Platinum-based chemotherapy regimens are highly effective in children with extracranial MGCT, especially those with early-stage disease. Different study groups have reported overall and event-free survival rates in the 95% range for stage I-II patients, while overall and disease-free survival rates of 70-85% have been reported for stage III-IV patients [7, 16, 19, 30, 31]. Our 5-year overall and disease-free survival rates were $86.5 \pm 6.4\%$ and $80.7 \pm 7.1\%$, respectively. Considering 67% of our patients had advanced stage disease, our results are consistent with the literature.

In our center, 18F-fluorodeoxyglucose (FDG) positron emission tomography / computed tomography (PET / CT) is not routinely performed for pediatric patients with germ cell tumors. The use of 18F-FDG PET / CT scanning in adult GCT management is useful for evaluating large (> 3 cm) residual mass after chemotherapy for pure seminoma and may be considered in some patients with elevated tumor markers without evidence of disease on conventional imaging [32]. 18F-FDG PET / CT is not helpful in staging or evaluating mature teratoma or residual non-seminomatous lesions, therefore PET is not indicated for post-chemotherapy evaluation of nonseminomatous advanced testicular germ cell tumors [33]. Both teratoma and necrosis lack FDG avidity on PET scaning and therefore, a negative PET does not eliminate the need for surgical resection. Their biological behavior may differ between adult and pediatric germ cell tumors. Previous pediatric GCT studies describing the benefit of 18F-FDG PET / CT have evaluated a limited number of patients [34-36]. In the pediatric GCT study, which has the largest series in the literature (n: 9 patients), PET has shown lesions that were not detected on CT, causing a change in treatment management in 33% of patients [36]. However, studies in this field include very limited patient numbers, and

since it is a rare tumor, multi-center studies and larger cohorts are needed to be evaluated.

Children with recurrent/progressive extragonadal GCT are characterized by a poor prognosis. For recurrent pediatric GHTs, high-dose chemotherapy (HDC) and hematopoietic stem cell transplantation (HSCT) can be considered salvage therapy [13].

In one European series, to better characterise the role of HDC with HCST as salvage therapy for children with extragonadal GCT, the large database of the patients registered with the European Group for Blood and Marrow Transplantation (EBMT) was reviewed. Ten of 23 children with relapsed/recurrent extragonadal GHTs achieved long-term disease-free survival (median follow-up, 66 months) after receiving HD chemotherapy with stem cell support [37]. HDC with HCST has been shown to provide impressive long-term remission as salvage therapy in children with extragonadal extracranial GHTs.

Pediatric oncology groups have adapted their experience in the treatment of adults to the pediatric age group. Using a risk-based approach to treatment, COG developed a "functional" classification based on tumor location, histological type, and stage, and determined 3 risk groups [30].

The Malignant Germ Cell Tumor International Collaborative evaluated 25 years of experience encompassing 591 patients in order to determine prognostic factors in pediatric and adolescent patients [19]. When they evaluated the effects of age, disease stage, disease site, α FP reduction, histology, and the presence of gonadal dysgenesis on prognosis, it was determined that stage IV disease (p=0.001), age ≥ 11 years (p<0.001), and ovarian location (p<0.001) were prognostic factors associated with lower survival. In this study, when the factors that may affect the prognosis such as the histological type, location, disease stage, gender, and age of the tumor were evaluated, no statistically significant difference was found in terms of survival. This may be because MGHT is a very heterogeneous group and the number of our patients is limited. Extracranial germ cell tumors are a rare pediatric malignancy. This cohort has a relatively small number of patients as it studies a rare tumor group of a single center. Although we showed differences in the relationship between age, stage, tumor location, and survival in our study, we could not show statistical significance due to the small size of the study group.

Conclusion

In the treatment of MGCTs, conservative surgery, a watch-and-wait approach for stage I patients, and platinum-based chemotherapy regimens yield favorable outcomes. The clinical features and treatment outcomes of the patients in our series were consistent with the literature. The fact that most of our patients were symptomatic at presentation and had advanced stage disease when diagnosed highlights the importance of detailed evaluation and examination. Although patients with early stage disease have very good outcomes with current treatment, new treatment approaches are needed for patients with advanced and relapsing disease.

Ethics

Conflict of Interest: No conflict of interest was declared by the authors.

Financial Disclosure: The authors declared that this study received no financial support.

References

- Shaikh F, Murray MJ, Amatruda JF, Coleman N, Nicholson JC, Hale JP, et al. Paediatric extracranial germ-cell tumours. Lancet Oncol 2016;17:149-62.
- McIntyre A, Gilbert D, Goddard N, Looijenga L, Shipley J. Genes, chromosomes and the development of testicular germ cell tumors of adolescents and adults. Genes Chromosomes Cancer 2008;47:547-57.
- Parida L. Nonurological malignancies in children. J Indian Assoc Pediatr Surg 2014;19:31-7.
- Dharmarajan H, Rouillard-Bazinet N, Chandy BM. Mature and immature pediatric head and neck teratomas: A 15-year review at a large tertiary center. Int J Pediatr Otorhinolaryngol 2018;105:43-7.
- Olson TA. Germ Cell Tumors. 6th edition. 125 London Wall, London EC2Y 5AS, UK: Mica Haley. 1, 2016.
- Billmire D, Vinocur C, Rescorla F, Cushing B, London W, Schlatter M, et al. Outcome and staging evaluation in malignant germ cell tumors of the ovary in children and adolescents: an intergroup study. J Pediatr Surg 2004;39:424-9.
- Göbel U, Schneider DT, Calaminus G, Haas RJ, Schmidt P, Harms D. Germ-cell tumors in childhood and adolescence. GPOH MAKEI and the MAHO study groups. Ann Oncol 2000;11:263-71.
- Hawkins EP. Germ cell tumors. Am J Clin Pathol 1998;109(4 Suppl 1):82-8.
- Schneider DT, Calaminus G, Koch S, Teske C, Schmidt P, Haas RJ, et al. Epidemiologic analysis of 1,442 children and adolescents registered in the German germ cell tumor protocols. Pediatr Blood Cancer 2004;42:169-75.
- Horton Z, Schlatter M, Schultz S. Pediatric germ cell tumors. Surg Oncol 2007;16:205-13.
- 11. Marina NM, Cushing B, Giller R, Cohen L, Lauer SJ, Ablin A, et al. Complete surgical excision is effective treatment for children

with immature teratomas with or without malignant elements: A Pediatric Oncology Group/Children's Cancer Group Intergroup Study. J Clin Oncol 1999;17:2137-43.

- Einhorn LH, Donohue J. Cis-diamminedichloroplatinum, vinblastine, and bleomycin combination chemotherapy in disseminated testicular cancer. Ann Intern Med 1977;87:293-8.
- PDQ Pediatric Treatment Editorial Board. Childhood Extracranial Germ Cell Tumors Treatment (PDQ®): Health Professional Version, 2021. (https://www.ncbi.nlm.nih.gov/ books/NBK65877/)
- Islam Nasir IU, Ashraf MI, Ahmed N, Shah MF, Pirzada MT, Syed AA, et al. Clinical profile, treatment and survival outcomes of peadiatric germ cell tumours: A Pakistani perspective. J Pak Med Assoc 2016;66(Suppl 3):119-21.
- Lin X, Wu D, Zheng N, Xia Q, Han Y. Gonadal germ cell tumors in children: A retrospective review of a 10-year single-center experience. Medicine (Baltimore) 2017;96:e7386.
- 16. Mann JR, Raafat F, Robinson K, Imeson J, Gornall P, Sokal M, et al. The United Kingdom Children's Cancer Study Group's second germ cell tumor study: carboplatin, etoposide, and bleomycin are effective treatment for children with malignant extracranial germ cell tumors, with acceptable toxicity. J Clin Oncol 2000;18:3809-18.
- Drozyńska E, Połczyńska K, Popadiuk S, Niedzwiecki M, Wiśniewski J, Balcerska A, et al. [Characteristics of extracranial malignant germ cell tumours in two age groups of children (0-10 and 10-18 years). Multicentre experiences]. Med Wieku Rozwoj 2011;15:16-24.
- Güler E, Tezer Kutluk M, Büyükpamukçu N, Caglar M, Varan A, Akyüz C, et al. Testicular germ cell tumors in childhood: treatment results of 52 patients. Pediatr Hematol Oncol 2004;21:49-56.
- Frazier AL, Hale JP, Rodriguez-Galindo C, Dang H, Olson T, Murray MJ, et al. Revised risk classification for pediatric extracranial germ cell tumors based on 25 years of clinical trial data from the United Kingdom and United States. J Clin Oncol 2015;33:195-201.
- Rescorla FJ. Pediatric germ cell tumors. Semin Pediatr Surg 2012;21:51-60.
- Billmire DF. Malignant germ cell tumors in childhood. Semin Pediatr Surg 2006;15:30-6.
- 22. Poynter JN, Amatruda JF, Ross JA. Trends in incidence and survival of pediatric and adolescent patients with germ cell tumors in the United States, 1975 to 2006. Cancer 2010;116: 4882-91.
- 23. Cecchetto G. Gonadal germ cell tumors in children and adolescents. J Indian Assoc Pediatr Surg 2014;19:189-94.
- Gershenson DM. Management of ovarian germ cell tumors. J Clin Oncol 2007;25:2938-43.

- Pienkowski C, Baunin C, Gayrard M, Moulin P, Escourrou G, Galinier P, et al. Ovarian masses in adolescent girls. Endocr Dev 2004;7:163-82.
- Terenziani M, D'Angelo P, Inserra A, Boldrini R, Bisogno G, Babbo GL, et al. Mature and immature teratoma: A report from the second Italian pediatric study. Pediatr Blood Cancer 2015;62:1202-8.
- Schlatter M, Rescorla F, Giller R, Cushing B, Vinocur C, Colombani P, et al. Excellent outcome in patients with stage I germ cell tumors of the testes: a study of the Children's Cancer Group/Pediatric Oncology Group. J Pediatr Surg 2003;38:319-24.
- Wood L, Kollmannsberger C, Jewett M, Chung P, Hotte S, O'Malley M, et al. Canadian consensus guidelines for the management of testicular germ cell cancer. Can Urol Assoc J 2010;4:19-38.
- 29. Green DM. Chemotherapy for the treatment of children and adolescents with malignant germ cell tumors. J Clin Oncol 2008;26:3297-8.
- 30. Malogolowkin MH, Krailo M, Marina N, Olson T, Frazier AL. Pilot study of cisplatin, etoposide, bleomycin, and escalating dose cyclophosphamide therapy for children with high risk germ cell tumors: a report of the children's oncology group (COG). Pediatr Blood Cancer 2013;60:1602-5.
- Rescorla FJ, Sawin RS, Coran AG, Dillon PW, Azizkhan RG. Long-term outcome for infants and children with sacrococcygeal teratoma: a report from the Childrens Cancer Group. J Pediatr Surg 1998;33:171-6.
- 32. Feldman DR. State-of-the-Art Management of Germ Cell Tumors. Am Soc Clin Oncol Educ Book 2018;38:319-23.
- Aparicio J; Spanish Germ Cell Cancer Group. Positron emission tomography (PET) is not indicated in the postchemotherapy evaluation of advanced non-seminomatous testicular germ cell tumors. Clin Transl Oncol 2014;16:509-10.
- Kleis M, Daldrup-Link H, Matthay K, Goldsby R, Lu Y, Schuster T, et al. Diagnostic value of PET/CT for the staging and restaging of pediatric tumors. Eur J Nucl Med Mol Imaging 2009;36:23-36.
- Murphy JJ, Tawfeeq M, Chang B, Nadel H. Early experience with PET/CT scan in the evaluation of pediatric abdominal neoplasms. J Pediatr Surg 2008;43:2186-92.
- Hart A, Vali R, Marie E, Shaikh F, Shammas A. The clinical impact of (18)F-FDG PET/CT in extracranial pediatric germ cell tumors. Pediatr Radiol 2017;47:1508-13.
- De Giorgi U, Rosti G, Slavin S, Yaniv I, Harousseau JL, Ladenstein R, et al. Salvage high-dose chemotherapy for children with extragonadal germ-cell tumours. Br J Cancer 2005;93:412-7.